Section: Miscellaneous



Original Research Article

CLINICOPATHOLOGICAL HISTOMORPHOLOGICAL **EVALUATION LESIONS** IN **HYSTERECTOMY** MYOMETRIAL SPECIMEN - A TERTIARY CARE HOSPITAL BASED STUDY

U. Bharathi¹, P. Priyatharsini², J. Priyadharisini³

: 05/02/2025 Received Received in revised form: 23/03/2025 Accepted : 09/04/2025

Corresponding Author:

Dr. U. Bharathi

Associate Professor, Sri Lakshmi Narayana Institute of Medical Sciences, Puducherry, India. Email: bharathi25nov@gmail.com

DOI: 10.70034/ijmedph.2025.2.48

Source of Support: Nil, Conflict of Interest: None declared

Int J Med Pub Health

2025; 15 (2); 268-271

ABSTRACT

Background: Hysterectomy is performed for various uterine pathologies like fibroids, endometriosis, uterine prolapse and various types of cancer. Hysterectomy is the most common gynaecological study performed in women. It is a life saving procedure and it improves the quality of life. Myometrial lesions account for the majority of causes for abnormal uterine bleeding. Aims and objectives: 1. The aim of this study is to analyse the various spectrum of histomorphological lesions in uterus from hysterectomy specimen.

2. Correlation of preoperative clinical diagnosis with histopathological diagnosis in hysterectomy specimens

Materials and methods:

This study is a prospective and a retrospective analysis of 80 hysterectomy specimens reported to the department of Pathology, January 2020-2021 in Sri Lakshmi Narayana institute of medical sciences. The histopathological findings of hysterectomy specimens were noted and these findings are correlated with clinical diagnosis

Results: The most common type of hysterectomy was total abdominal hysterectomy with bilateral salpingo-ophorectomy (52.5%). Most common clinical diagnosis is fibroid. Most common age group was 41-50yrs. The most common clinical indication for hysterectomy was fibroid uterus. In case of myometrium leiomyomas are the most common lesions followed by adenomyosis.

Conclusion: The histomorphological analysis is mandatory for all hysterectomy specimens for confirming the preoperative clinical diagnosis and to improve the quality of life.

INTRODUCTION

Uterus and cervix are important female genital organs. Uterus is a hormone responsive female reproductive organ.^[1] Important function of uterus includes cyclical shedding of endometrium and pregnancy. Corpus uteri includes endometrium and myometrium. Anatomically uterus is composed of endometrium, myometrium and perimetrium. The lesions of the corpus of the uterus along with pathologies of cervix together constitutes most of the patient visit to the gynaecologist.^[2] aMyometrium of uterine corpus is composed of smooth muscles and gives rise to various neoplastic and non neoplastic lesions⁽³⁾. Prevalence of uterine and adnexal pathologies are varied and the lesions that affect the uterine corpus constitute bulk of gynaecological pathologies like hyperplasias, polyps, adenomyosis, fibroids, endometriosis, inflammatory lesions like

¹Associate Professor, Sri Lakshmi Narayana Institute of Medical Sciences, Affiliated to BIHER Puducherry, India.

²Assistant Professor, Department of Pathology, Vinayaka Mission Medical College & Hospital, Vinayaka Mission's Research Foundation, Deemed to be University, Karaikal, Puducherry, India.

³Professor, Sri Lakshmi Narayana Institute of Medical Sciences, Affiliated to BIHER, Puducherry, India.

PID and neoplastic proliferations.[10] Some of the most common complaints of women presenting to gynaecological clinic are vaginal discharge, bleeding per vaginum, difficulty in micturition, abdominal pain, menstrual irregularities, post menopausal bleeding, postcoital bleeding and prolapse.[4] Most common benign tumors of myometrium are leiomyomas. These benign tumors are often symptomatic and 20-30 % of them occur in women of reproductive age group.^[5] Leiomyomas have exces of estrogen receptor compared to normal myometrium and hence are estrogen dependant. [6,7] The most important clinical manifestation is menorrhagia (in 30% of cases). Dysmenorrhoea, abdominal pain, mass, pressure symptoms, infertility and repeated miscarriages may be the presenting symptoms.^[8] 50% of the leiomyomas asymptomatic.

The second most common frequently found lesion in the myometrium is adenomyosis. The clinical diagnosis of adenomyosis is difficult because of its non specific symptoms. Patients usually presents with menorrhagia and dysmenorrhoea. frequency of adenomyosis histologically varies from 5-70%.^[9] One of the most commonly performed gynaecological surgery is hysterectomy. Historically Charles Clay performed the first subtotal hysterectomy in Manchester England in 1843 and the first Total abdominal hysterectomy was done in 1929.[11] It's a successful surgery in terms of patient satisfaction and symptom relief. There are 2 types of hysterectomy. One is vaginal and other is abdominal hysterectomy. Histopathological examination of hysterectomy specimens is very essential for diagnosis and further treatment. The Prevalence of myometrial lesions of uterus varies from one country to another and from one region to another within the country. This study is entitled to study various gross and histopathological spectrum of various lesions of myometrium and to correlate the preoperative findings with histopathological findings.

MATERIALS AND METHODS

The present study was a retrospective study of the gross and histopathological findings of uterus in 80 hysterectomy specimens received in the Department of Pathology, Sri Lakshmi Narayana institute of medical sciences, Puducherry over a period of one year from Jan 2020 to Jan 2021.

Inclusion criteria: All hysterectomy specimens with uterine indications for hysterectomy irrespective of type of surgery were included in the study.

Exclusion criteria: Hysterectomy specimens with indications for pathologies related to fallopian tubes and ovaries and cervix were omitted from the study. The hysterectomy specimens received were immediately transferred into 10% fresh formalin. After 24 hours fixation, the specimen was examined grossly and necessary sections were obtained from uterus that includes endometrium, myometrium, ectocervix and endocervix. Additional bits were taken depending on the pathology present. The tissue bits were then processed in tissue processor and then paraffin blocks were made and care was taken to ensure proper labelling of the paraffin blocks. Approximately 2-3µ thick sections were cut with the help of microtome and were stained routinely by Hematoxylin and Eosin stain and special stains were used wherever necessary. The histopathological findings of uterus were then noted and these findings were then correlated with clinical diagnosis. Requisition form without proper clinical information or particulars of the patient were excluded. Analysable data from histopathology database were analysed using SPSS 16.0 version. The study was aimed to evaluate the wide range of pathological lesions and commonly involved pathology in the hysterectomy specimens and correlation of the preoperative clinical diagnosis with histopathological diagnosis.

RESULTS

Table 1: Age distribution of case presenting with lesion in corpus uteri S.no Age in years Number of cases Percentage 21-30 4 5% 31-40 3 57.5% 41-50 46 51-60 3.75% 3

Table 2: Clinical indication for hysterectomy

| s.no | Clinical diagnosis | Number | Percentage |
|------|--------------------|--------|------------|
| 1 | Fibroid | 45 | 56.25% |
| 2 | UV prolapse | 20 | 25% |
| 3 | Adenomyosis | 9 | 11.25% |
| 4 | AUB | 2 | 2.5% |
| 5 | Abdominal mass | 1 | 1.25% |
| 6 | Endometrial polyp | 3 | 3.75% |

Table 3: Histopathological spectrum of lesions in hysterectomy specimens

| s.no | Histopathological diagnosis | Number of cases | Percentage |
|------|-----------------------------|-----------------|------------|
| 1 | Leiomyoma | 49 | 61.25% |
| 2 | Adenomyosis | 10 | 12.5% |
| 3 | Leiomyoma; adenomyosis | 9 | 11.25% |
| 4 | Leiomyomatous polyp | 2 | 2.5% |
| 5 | Unremarkable | 10 | 12.5% |

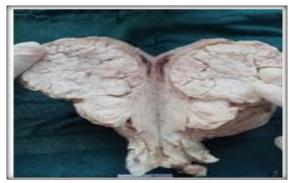

Figure 1: Gross image of large intramural leiomyoma showing well circumscribed, whitish whorled mass

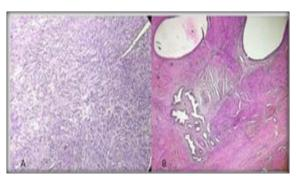

Figure 2A:Section Stained with Haematoxylin and Eosin Stain (40x) Leiomyoma Showing Mass Composed of Elongated Spindle Shaped Cells Arranged in Fascicles

Figure 2B: Section Stained with Haematoxylin and Eosin Stain (10x) Myometrium showing adenomyosis (Endometrial Glands & Stroma)

DISCUSSION

The history of knowledge of the uterine corpus is as interesting as ever. Hippocrates (460-377 B.C.) stated that uterus has several cavities allowing one gestation in each. Famous sketches of Leonardo Da Vinci (1452-1519) revealed the uterus to contain only one cavity.[12] Langenbeck and John Collins performed vaginal hysterectomy specimen which was unsuccessful. Later fenger performed and described the modern operation of vaginal hysterectomy. Amussat (1840) performed the first recorded Brodel's illustrated myomectomy. Max Richardson's technique of total abdominal hysterectomy.^[13] Hysterectomy is the most commonly performed gynaecological study world wide. Many women wish to preserve their fertility and hence hysterectomy has social, psychological, hormonal and sexual effect on females life. Hence the indication and justification for hysterectomy should be appropriate. It gives maximum extent of symptom relief, satisfaction and definitive treatment for patients. So here comes the role of histopathology which is the gold standard method in confirming the clinical diagnosis.

The main aim of this study is to understand the histopathological spectrum of myometrial lesions and their correlation with preoperative diagnosis. In this study a total of 80 hysterectomies which were submitted to the department of pathology for histopathological diagnosis were included. There were total of 80 patients included in this study as described in table 1. Among which the most common age group is 41-50 years which is in concordance with other studies. [14,15] 51.5% of patients had hysterectomy from this age group. The mean age of all patients with myometrial lesions is 46.5 yrs, [16] and the age range is from 20 – 60 yrs. The youngest patient in this study is 22 yrs and the oldest patient is 60 years.

The most common preoperative clinical diagnosis for hysterectomy as given in table 2 is fibroid (56.25%) followed up uterine prolapse (25%). Our study is concordant with the study conducted by Ajmera et al. and Archana et al. and Sachin et al.^[17,18,19] but discordant with the study done by Shakira et al. (20). In the present study 39 (48.7%) patients among 80 had clinicopathological correlation. This is in concordance with Gupta G et al. (46.4%) (21)

The most common route of hysterectomy is total abdominal hysterectomy with bilateral salpingoopherectomy (62.5%) which is correlated with studies.[16,17] previous The indication for hysterectomy depends upon the clinical features and diagnosis. Pathology in the uterus varies from benign to malignant. Type of hysterectomy depends on the pathology involved and the age of the patient. Total abdominal hysterectomy is associated with increased post-operative complications, prolonged hospital stay and is expensive when compared to other types; If the lesion is confined to the uterus vaginal hysterectomy is the treatment of choice as it carries less risk. [23] Leiomyoma can occur anywhere in the myometrium. Grossly the most common location was intramural (73.5%) followed by mixed (11.25%), submucosal (8.25%) and subserosal (6.25%). Histopathologically the most common myometrial lesion is leiomyoma (61.25%).[22] This is similar to a study done by study done by Rahat et al. In a large study of histomorphological features of leiomyomas done in 1845 hysterectomy specimens by Manjula et al. [25] over a period of 2 years there were 23.90 % cases of neoplastic lesions of myometrium of which 99.54 % were leiomyomas. Second most common lesion is adenomyosis (12.5%) and then leiomyoma with adenomyosis (11.25%). There were no malignant cases encountered in the present study.

Leiomyoma is the most common benign tumor encountered in our study. Most women are asymptomatic while others may have dysmenorrhea, increased frequency of urination due to pressure effects of fibroid on bladder. Leiomyoma also causes mild to severe lower back pain. Leiomyomas undergo secondary changes which can be seen grossly as necrosis, infarction, haemorrhage and other degenerative changes. Microscopic examination of leiomyomas shows whorled and anastomosing fascicles of spindle shaped to fusiform cells of similar size. These cells have abundant fibrillar and eosinophilic cytoplasm with an elongated nuclei having finely dispersed chromatin with inconspicous nucleoli.[24] The second most common myometrial lesion seen in present study was adenomyosis. Posterior wall of the uterus is the most commonly involved region by adenomyosis. In mild cases the size of the uterus remains unchanged. Superficial invasion of endometrial glands and stroma into the myometrium is called superficial adenomyosis. Deep adenomyosis is when penetration is clearly within the gross myometrium causes and microscopic pathology.[24] The diagnostic criteria adenomyosis is presence of endometrial glands and stroma at least one low power field below the basal layer of endometrial gland which is surrounded by myometrium. Preoperative diagnosis of adenomyosis is difficult and its done very rarely. There is no specific clinical symptom of its own and its usually diagnosed histopathologically. 11.25% of cases had both leiomyoma and adenomyosis. associations have been seen in various other studies.

CONCLUSION

The present study gives data about various spectrum of myometrial lesions in hysterectomy specimens. Histopathological examination is the gold standard technique to confirm the preoperative clinical diagnosis. The histomorphological analysis was found to correlate well with clinical findings. However few lesions were incidental findings. In order to ascertain proper postoperative care and patient management it is essential to subject all hysterectomies to histopathological examination.

REFERENCES

- Crum CP. Body of uterus and endometrium: Kumar V, Abbas AK, Fausto N, Eds. Robbins and Cotran Pathologic Basis of Disease 7th ed. Philadel-phia: Saunders. 2004;1089-90
- Qamar-Ur-Nisa, Habibullah, Shaikh TA, Hemlata, Memon F, Memon Z. Hystrectomies; An audit at a tertiary care hospital. Prof Med J 2011;18(1):46–50.
- 3. Lora Hedrick Ellenson, Edyta C, Pirog, The female genital tract. In Kumar, Abbas, Fausto, Aster editors, Robbins and

- Cotran Pathological basis of disease. 8th edition, India; ELSEVIER:2011, P.1036
- Rock JA, Jones HW. Telinde's Operative gynecology.10th edn. New Delhi: Wolters Kluwer Pvt. Ltd., 2009
- BrandlyJP. Uterine fibroids "What every women should know, treatment choices for benign uterine conditions www.Obgyn.netaservices of Eleconcorp
- Rein MS, BarbieriRL, Friedman AJ. Progesterone: A critical role in pathogenesis of uterinemyomas. Am J Obst Gynecol 1995;172(1)14-8.
- 7. Smith SK. Regulation of fibroid growth: time for a rethink? Br J Obst Gynaecol 1993; 100:977-8
- S Begum, S Khan audit of leiomyoma uterus at khyber teaching hospitalPeshawar,J
- Prat J, Female reproductive system. In: Damjanov I and Linder J. Anderson's Pathology, 10th ed, Mosby- Year Book, 1996;2:2261-2275. Ayub Med Coll Abbottabad,2004 ayubmed.edu.pk
- Marc Bazot, Annie Cortez et al. Ultrasonography compared with magnetic resonance imaging for the diagnosis of adenomyosis: Correlation with histopathology. Human Reproduction. 2001; 16(11): 2427-2433
- John, A., Rock, M. D., Jhon, D., & Thompson, M.D. (2003).
 Telind's Operative Gynaecology. 1st edition Lipincott Ravenplace
- Gershenson DM, Decherny AH and Curey SL. 'Uterine surgery' in Operative Gynaecology. WB Saunders Company, U.S.A. 1993; 353-54.
- Thompson JD and Rock JA. Telinde's Operative Gynecology. J.B. Lippincott Company, Philadelphia, Pennsylvania. 10th ed Chapters 1, 13 and 27. 2008; 1-10, 297-99, 663-68
- Adelusola KA, Ogunniyi SO. Hysterectomies in Nigerians: histopathological analysis of cases seen in ile-ife. Niger Postgrad Med J 2001;8(1):37-40
- Sarfraz T, Tariq H. Histopathological findings in menorrhagia: a study of 100 hysterectomy specimens. Pak J Pathol 2005;16(3):83-85
- Harshal A. Patil, Archana Patil and Suresh V. Mahajan. Histopathological Findings in Uterus and Cervix of Hysterectomy Specimens. MVP J Med Sci 2015;2(1):26–29
- Ajmera SK, Mettler L, Jonat W. Operative spectrum of hysterectomy in a German University hospital, a retrospective analysis. J Obstet Gynaecol India. 2006;56(1):59-63
- Archana B, Michelle F. Evaluation and histopathological correlation of abnormal uterine bleeding in perimenopausal women. Bombay Hospital J. 2010;52(1):69-72
- Sachin AK, Mettler L, and Jonat W. Operative spectrum of hysterectomy in a German university hospital. J Obstet Gynecol India. 2006;56(1):59-63
- Shakira P, Subhana T. A clinicopathological review of elective abdominal hysterectomy. J Surg Pakistan. 2008:13(1):26-9
- Gupta G, Kotasthane DS, Kotasthane VD. Hysterectomy: A clinico-pathological correlation of 500 Cases. The Int J Gynaecol Obstet. 2010;14(1)
- Forae GD, Aligbe JU. Histopathological patterns of endometrial lesions in patients with abnormal uterine bleeding in a cosmopolitan population. J Basic Clin Reprod Sci 2013; 2:101-4. Crossref
- 23. Sreedhar VV, Ch. Jyothi, Sailaja V, et al. Histopathological spectrum of lesions of hysterectomy specimens a study of 200 cases. Saudi J Pathol Microbiol 2016;1(2):54-59
- Hendrickson MR, Kempson RL. Pure mesencymal neoplasms of the uterine corpus. In: Fox H, edr. Obstetrical & Gynaecological Pathology. 4th edn. New York: Churchill Livingstone 1995: p. 511-586
- Chandrashekar HR, Manjula K, Kadam SR. Variants of leiomyoma: histomorphological study of tumors of myometrium. Journal of South Asian Federation of Obstetrics and Gynaecology 2011;3(2):89-92.